

A high-contrast, black and white close-up photograph of a man's face, smiling broadly with his mouth open, showing his teeth. The image is heavily stylized with a grainy, high-contrast aesthetic, featuring several small black triangles and lines overlaid on the forehead and eyes.

Fig. 2



Fig. 3A



Fig. 3B

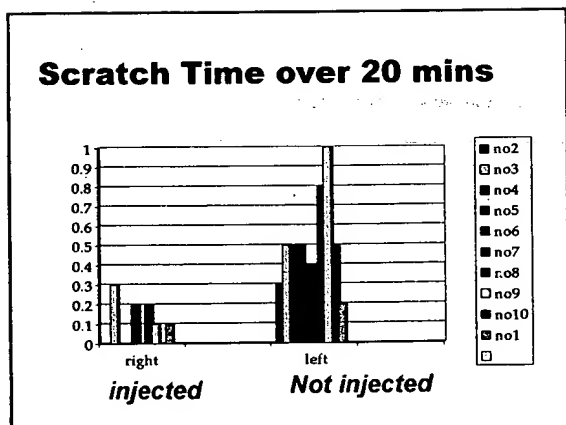

Fig. 4

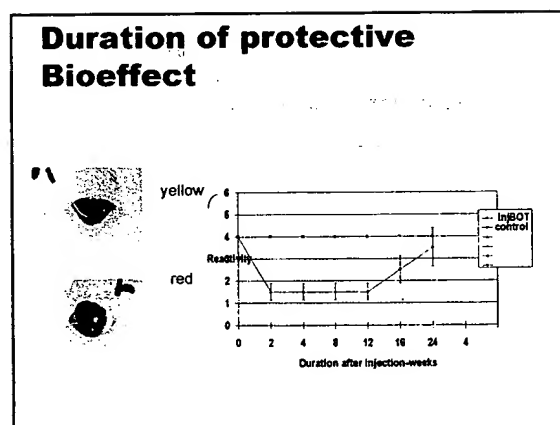

Fig. 5

allergic
blepharoconjunctivitis



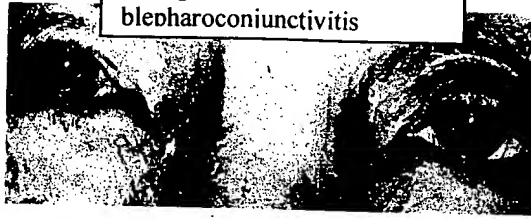

Injected eye, note less conjunctival
vasodilation, and redness, less
irritation and less itching.

Injected with type A botulinum toxin
5 LD 50 units

Fig. 6



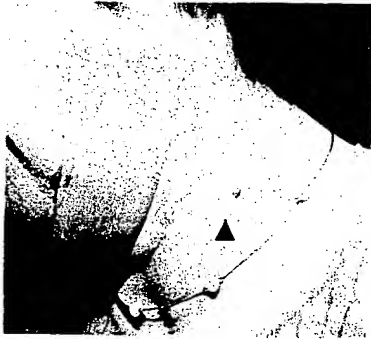

Fig. 7A



Fig. 7B



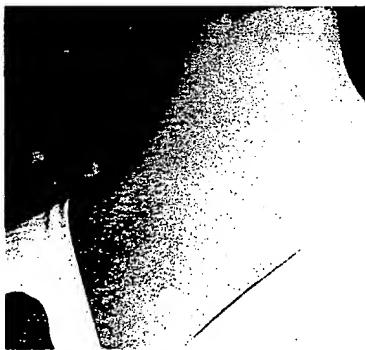

Fig. 7C

Fig. 7D



Fig. 8A



Fig. 8B